

# **Localization of Osteocalcin in Amelogenin-Propolis Coated Dental Implants in Rabbits**

Bushra Habeeb Al-Molla<sup>1</sup>\* Nada Al-Ghaban<sup>2</sup>
1. College of Dentistry, Kufa University, Najaf, Iraq
2. College of Dentistry, Baghdad University, Baghdad, Iraq
\* E-mail of the corresponding author:bushrahist@yahoo.com

#### **Abstract**

Dental implant is an artificial tooth root fixed into the jaws to hold a replacement tooth or bridge. Functional surface modifications by organic material such as amelogenin/propolis coating seem to enhance early perimplant bone formation. The aim of the study was to evaluate the expression of osteocalcin as bone formation markers in amelogenin/propolis coated and uncoated implant in interval periods(1,2 and 4 weeks). Commercially pure Titanium(cpTi) implants, coated with amelogenin/ propolis, were placed in the tibias of 30 New Zealand white rabbits, histological and immunohistochemical tests for detection of expression of osteocalcin were performed on all the implants of both control and experimental groups for (1,2 and 4 weeks) healing intervals. Histological finding for coated titanium implant with amelogenin/ propolis illustrated an early bone formation, mineralization and maturation in comparison to control. Immunohistochemical finding showed that positive reaction for osteocalcin was expressed by osteoblast cells (OB)at implants coated with amelogenin/ propolis, indicating that bone formation &maturation was accelerated by adding biological materials as a modification modality of implant surface. The present study concludes that coating of implants with amelogenin/ propolis showed increment in osseointegration in short interval period.

**Keywords**: amelogenin, propolis, dental implant, biochemical bone markers, osteocalcin and osseointegration.

#### 1. Introduction

Dental implant is an artificial tooth root fixed into the jaws to hold a replacement tooth or bridge(Alghamdi etal. 2013). Titanium is widely used for dental implants because of its biocompatibility, mechanical strength and plasticity for prosthetic design. Osseointegration refers to the growth of bone as it incorporates surgically implanted materials (Bougas etal. 2012). In order to enhance bone formation, implants have been coated with bone specific biomolecules (Geng-Sheng et al. 2009). Many kinds of bioactive materials used to coat the surfaces of dental implants (Oida etal. 2002). Amelogenins is the major organic component in the enamel matrix of developing teeth and plays an important role in enamel biomineralization (Haze etal. 2007). Amelogenins are hydrophobic enamel proteins secreted by ectodermal cells - ameloblasts - during enamel. Osteoblasts, odontoblasts and bone marrow stromal cells also express the amelogenin (Veis etal. 2000). Propolis is the most important chemical weapon of bees against pathogenic microorganisms. It is a sticky, resinous substance collected by honey bees from the sap, leaves, and buds of plants, and then mixed with secreted beeswax( Hellner etal. 2008). Study by Chai etal. 2005, investigated that the attenuation of osteoclastogenesis & induction of osteoclast apoptosis through the inhibition of nuclear factor-kB (key regulator of osteoclast differentiation, activation & survival activation by the propolis caffeic acid phenethyl ester, this might be useful for the treatment of osteolysis attended with enhanced osteoclast formation & activation. Sabir etal. 2005, reported the Propolis is capable of stimulating the production of (TGF)-beta1. Osteocalcin, the γ-carboxyglutamic acidcontaining protein, which in most species is the predominant noncollagenous protein of bone and dentin, has been postulated to play roles in bone formation and remodeling(AL-Zubaydi etal. 2011). Osteocalcin is secreted solely by osteoblasts and is pro-osteoblastic, or bone building, by nature. It is also implicated in bone mineralization and calcium ion homeostasis(Al-Ghani etal. 2011).

#### 2.Material and Methods

Sixty machined surface Iraqi implants from commercially pure titanium rod were inserted in 30 male adult white New Zealand rabbits. Two Titanium implants were placed in the tibia of each rabbit. The animals were scarified at 1, 2 and 4 weeks after implantation (10 rabbits for each interval). Animals were generally anaesthetized and atruamatic surgical technique was performed to prepare two holes in the tibia, amelogenin / propolis(AP) coated implant was inserted in one hole and uncoated implant (control) placed in the second one. All tissue specimens, samples and controls, were fixed in 10% neutral formalin and processed in a routine paraffin blocks. Each formalin-fixed paraffin-embedded specimen had serial sections were prepared as follows: 4µm thickness sections were mounted on clean glass slides for routine H&E staining procedure from each block of all studied sample. Other 4 sections of 4µm thickness were mounted on positively charged microscopic slides for immunohistochemical localization of osteocalcin. The procedure of the IHC assay was carried out in accordance with the manufacturer instructions of Anti-Osteocalcin antibody (ab13418) Abcam UK and



Detection Kits System (ab 94740) Abcam UK.

#### 3.Results

## 3.1 Histological examination

One week postoperatively, the AP-coated implant showed bone trabeculae filled thread area. Osteoblasts arranged on the periphery of these trabeculae and osteocytes were embedded within it(figure1). On the other hand, large number of fatty cells and blood vessels filled threads of uncoated implant (figure 2).

The histological picture of 2 weeks AP-coated implant illustrates dense bone thread that almost filled the entire threads of the implant with numerous osteocytes and few osteoblasts (figure 3). While the uncoated implants shows a number of active osteoblast and progenitor cells scattered within woven bone, with few thin bone trbeculea involve with preostecytes and ostecytes (figure 4).

Regarding 4 weeks postoperatively, the AP- coated implant reveled mature bone thread with haversian system (figure 5). The histological view of uncoated implants showed thin bone trabeculea filled implant threads (figure 6).

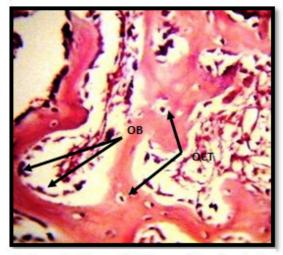

Figure1: View of AP-coated implant in 1 week interval Shows bone trabeculae osteoblast(OB), osteocytes (OCT), H&E X40

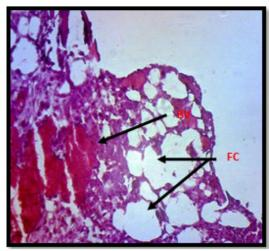

Figure 2: View of uncoated implant in 1 week interval, shows thread filled with large fat cell(FC), blood vessel(BV). H&E X20.

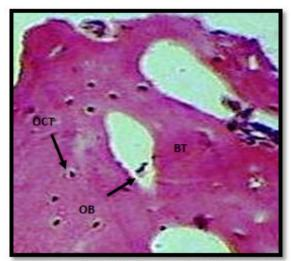

Figure 3:View of 2 weeks thread in APcoated implant show dense bone thread show bone trabeculae(BT), osteoblast(OB) and osteocyte (OCT), H&E X40

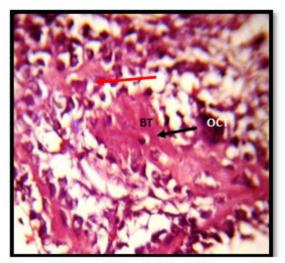

Figure4: View of 2 weeks thread in uncoated implant show thin bone trabeculae(BT), active osteoblast(OB), preosteocyte(red arrow) and osteocyte (OCT). H&E X40



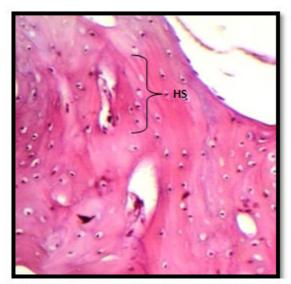

Figure5: View of 4 weeks thread in APcoated implant show mature bone thread with haversian system(HS).H&E X40.

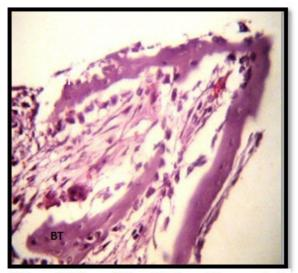

Figure6: View of 4 weeks thread in uncoated implant show thin bone trabeculae(BT), H&E X40

### 3.2 IHC examination for osteocalcin (OC)

The immunohistochemical staining with OC monoclonal antibody of 1 week AP-coated implants showed moderate positive expression in the osteoblasts, progenitor, steocytes cells and in extracellular matrix (figure7). While the uncoated implant showed negative expression of OC in progenitor and extracellular matrix in thread area (figure8). On the other hand, the OC expression was strong in osteoblasts, osteocytes and extracellular matrix of 2 weeks AP-coated implant (figure 9). The uncoated implant showed that OC expression was negative in the threads of the same interval (figure 10).

Furthermore, the localization of OC expression was negative in osteoblasts and osteocytes of 4 weeks interval of AP- coated implant (figure11). While uncoated implant showed moderate positive expression in osteoblasts, progenitor cell and in extracellular matrix (figure12).

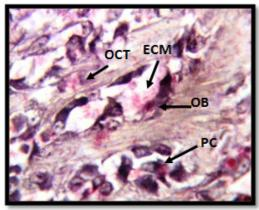

Figure7: View for positive IHCred stain for localization of OC of AP-coated implant for lweek interval, in osteoblasts (OB), osteocytes(OCT), progenitor cells (PC) and extracellular matrix (ECM), Fast red stain with counter stain hematoxylin, X100.

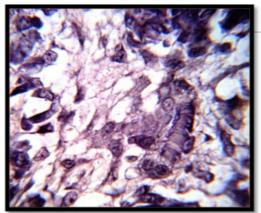

Figure 8: View for negative IHCred stain for localization of OC of uncoated implant for 1week interval, Fast red stain with counter stain hematoxylin, X100



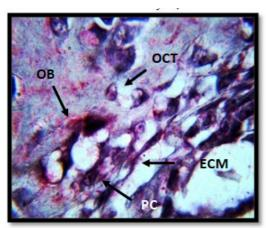

Figure9: View for positive IHCred stain for localization of OC of AP-coated implant for 2weeks interval, in osteoblasts (OB), osteocytes(OCT), progenitor cells (PC) and extracellular matrix (ECM), Fast red stain with counter stain hematoxylin, X100.

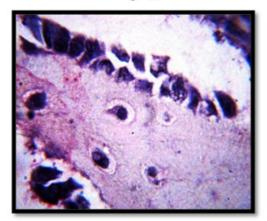

Figure 11: View for negative IHCred stain for localization of OC of AP-coated implant for 4weeks interval, Fast red stain with counter stain hematoxylin, X100

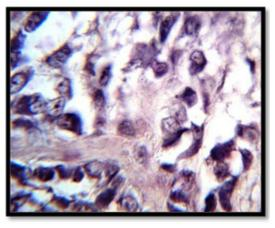

Figure 10: View for negative IHCred stain for localization of OC of uncoated implant for 2weeks interval, Fast red stain with counter stain hematoxylin, X100

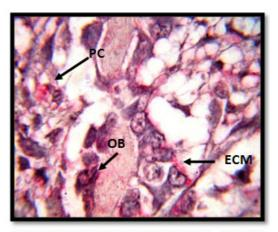

Figure 12: View for positive IHCred stain for localization of OC of uncoated implant of 4weeks interval in osteoblast(OB), progenitor cells (PC) and extracellular matrix (ECM), Fast red stain with counter stain hematoxylin, X100.

#### 4. Discussion

According to our knowledge there was no previous study concerning the combination of amelogenin and propolis coated implant, so this study regard as the first one. The results of this combination illustrate enhancement of bone formation around titanium implants by the formation of bone trabeculae from the first week interval and formation of mature bone in four weeks. This result agree with Tanimoto *et al.*, 2012, who found that amelogenins enhances the mineralization accompanied by the upregulation of bone markers in human bone marrow MSCs during osteogenic differentiation, suggesting a certain role of amelogenin in the modulation of osteogenic differentiation of MSCs. Al-Molla, 2007, showed that propolis increase the bone formation in one week in comparing to the control group. Also this study agree with **Altan** *et al.*, **2013**, **who found that the** use of propolis may hasten new bone formation at the expanded suture in rats after 12 days of mechanical retention. The amelogenin and propolis enhance mesenchymal stromal cell to differentiate to preosteogenic that secret OC and expressed by osteoblast. This study illustrate positive OC expression in active mitotic osteoblast, and progenitor cells in all Titanium-coated groups and negative in uncoated group at 1 week interval. This expression increased within 2 weeks after implantation and then decrease with time. This result agree with Novaes *et al.*, 2010, who reported that osteocalcin, as one of the important indicators of osteogenic differentiation and bone tissue formation, have been shown to express at higher levels on modified titanium surfaces.

Regarding negative expression of uncoated titanium implant after 2 weeks postoperatively was agree with study by Trombelli *et al.* 2008, who used the antibodies against osteocalcin, for osteoblast and osteocyte cells. In



control group, the density of positive cells increased from 4 weeks to 6–8 weeks.

So finally, mixing of bioinert propolis with a biological material (amelogenin protein), proved to increase the bioactivity of the product and to promote mechanical properties of the implant and enhanced the osseointegration during healing period. Osteocalcin marker regard as an important indicators of osteogenic differentiation and bone tissue formation, have been shown to express at higher levels on modified titanium surfaces especially in early healing periods(Novaes *et al.*, 2010).

#### Conclusion

Mixing of bioinert propolis with a biological material (amelogenin protein), proved to increase the bioactivity of the product and to promote mechanical properties of the implant and enhanced the osseointegration during healing period. Osteocalcin marker regard as an important indicators of osteogenic differentiation and bone tissue formation, have been shown to express at higher levels on modified titanium surfaces especially in early healing periods.

Suggested clinical application of amelogenin and propolis coating material for enhancing the osseointegration around the dental implant and in tooth extracted sockets in order to minimize symptoms associated with the healing process.

# Referances:

- 1. Alghamdi H, Cuijpers V, Wolke J, Beucken J and Jansen J (2013). Calcium-phosphate-coated Oral Implants Promote Osseointegration in Osteoporosis. *J Dental Research*.
- 2. Bougas K, Jimbo R, Xue Y, Mustafa K and Wennerberg A (2012). Implant Coating Agent Promotes Gene Expression of Osteogenic Markers in Rats during Early Osseointegration. *International Journal of Biomaterials*. 9
- 3. Geng-Sheng C, Yu C, Kun W, Fang-Rong D and Ning L (2009). Repressive but not activating epigenetic modifications are aberrant on the inactive X chromosome in live cloned cattle. Develop. *Journal of Growth Differ*, 51, 585–594.
- 4. Oida A, Nagano T, Yamakoshi Y, Ando H, Yamada M and Fukae M (2002). Amelogenin gene expression in porcine odontoblasts. *Journal of Dental Res*earch, 81(2): 103–108.
- 5. Haze A, Taylor A, Blumenfeld A, Rosenfeld E, Leiser Y, Dafni L, Shay B, Gruenbaum-Cohen Y, Fermon E, Haegewald S, Bernimoulin J and Deutsch D (2007). Amelogenin expression in long bone and cartilage cells and in bone marrow progenitor cells. *Journal of Anat Research*, 290, 455–460
- 6. Veis A, Tompkins K, Alvares K, Wei K, Wang L, Wang X, Brownell A, Jengh S and Healy K (2000). Specific Amelogenin Gene Splice Products Have Signaling Effects on Cells in Culture and in Implants *in Vivo. Journal of Bio Chem*, 275, 41263-41272.
- 7. Hellner M, Winter D, Georgi R and Munsted T (2008). Apitherapy: usage and experience in german bee keepers, *Journal of eCAM*, 5(4): 475-479.
- 8. Chai L, Ang E, Pavlos N, Yip K, Steer J, Joyce D, Zheng M and Xu J (2005). Caffeic acid phenethyl ester, a natural component of honeybee propolis induce osteoclast apoptosis and attenuates osteo-clastogenesis via the suppression of rankl-nduced NF-KB and NFAT activity. *ANZBMS, Annual Scientific Meeting*.
- 9. Sabir A, Tabbu C, Agustiono P and Sosroseno W (2005). Histological analysis of rat dental pulp tissue capped with propolis. *Journal of Oral Science*, 47(3): 135-138.
- 10. AL-Zubaydi T, Al-Hijazi, and Al-Ghani B (2011). In vivo study of the effect of collagen protein coated implant as compared with implants coated with a mixture of partially stabilized zirconia and collagen on Osseointegration. *Journal of Baghdad College Dentistry*, 23(special issue).
- 11. Al-Ghani B, Al-Hijazi A and AL-Zubaydi T (2011). In vivo immunohistochemical investegation of bone deposition at collagen coated Ti implant surface. *Journal of Baghdad College Dentistry*, 23.
- 12. Tanimoto K, Huang Y, Tanne Y, Kunimatsu R, Michida M, Yoshioka M, Ozaki N, Sasamoto T, Yoshimi Y, Kato Y and Tanne K (2012). Amelogenin Enhances the Osteogenic Differentiation of Mesenchymal Stem Cells Derived from Bone Marrow. *Journal of Cells Tissues Organs*, 196, 411–419.
- 13. Al-Molla B (2007). The effects of the Iraqi propolis on the artificial bony defects on the rabbit's mandible. Msc thesis, collage of Dentistry, University of Baghdad.
- 14. Altan B, Kara I, Nalcaci R, Ozan F, Erdogan S, Ozkut M and Inan S (2013). Systemic propolis stimulates new bone formation at the expanded suture A histomorphometric study. *Journal of Angle Orthodontist*, 83(2).
- 15. Novaes A, Souza S, Barros R, Pereira K, Iezzi G and Piattelli A (2010). Influence of Implant Surfaces on Osseointegration. *Journal of Brazilin Dental*, 21(6): 471-481.
- 16. Trombelli L, Farina R, Marzola A, Bozzi L, Liljenberg B, Lindhe J (2008). Modeling and remodeling of human extraction sockets. *Journal of Clinical Periodontol*, 35, 630–639.

The IISTE is a pioneer in the Open-Access hosting service and academic event management. The aim of the firm is Accelerating Global Knowledge Sharing.

More information about the firm can be found on the homepage: http://www.iiste.org

#### CALL FOR JOURNAL PAPERS

There are more than 30 peer-reviewed academic journals hosted under the hosting platform.

**Prospective authors of journals can find the submission instruction on the following page:** <a href="http://www.iiste.org/journals/">http://www.iiste.org/journals/</a> All the journals articles are available online to the readers all over the world without financial, legal, or technical barriers other than those inseparable from gaining access to the internet itself. Paper version of the journals is also available upon request of readers and authors.

#### MORE RESOURCES

Book publication information: <a href="http://www.iiste.org/book/">http://www.iiste.org/book/</a>

Recent conferences: <a href="http://www.iiste.org/conference/">http://www.iiste.org/conference/</a>

# **IISTE Knowledge Sharing Partners**

EBSCO, Index Copernicus, Ulrich's Periodicals Directory, JournalTOCS, PKP Open Archives Harvester, Bielefeld Academic Search Engine, Elektronische Zeitschriftenbibliothek EZB, Open J-Gate, OCLC WorldCat, Universe Digtial Library, NewJour, Google Scholar

























